



Case:11

Case: Advance Buccalmucosa treated with Herbal Medicines-
Shows great tumor shrinkage

Pt: ST

M/52

Objective Findings:



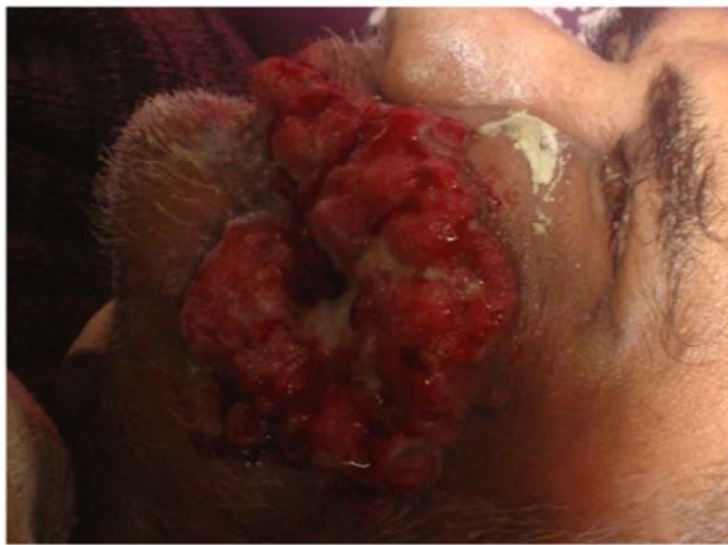

2nd Apr.
2008



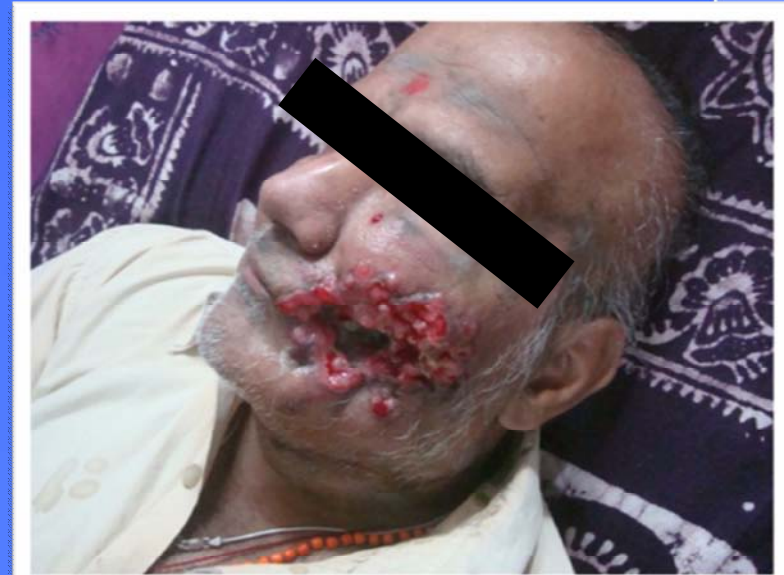

26th Apr.2008



Case:11

Case: Advance Buccalmucossa treated with Herbal Medicines- Shows great tumor shrinkage

Pt: ST

M/52

Conclusion:-

- ❖ Prevention cancer malformation.
- ❖ Mitigation of carcinogenic cell.
- ❖ Prevent fibrosis, Stimulating regeneration.
 - ❖ Anti-inflammatory activities.
- ❖ Safe and multidisciplinary action.
 - ❖ Increase Life expectancy

The huge tumor was shrieked and healthy soft tissue was noticed. Fungus growth was disappear and in addition pt feel well being. Therapy shows efficacy only in 3 weeks. It was a highly significant findings.